E-ISSN: 3023-784X

Advanced **Radiology** *and Imaging*

VOLUME 3 / ISSUE 2

**AUGUST
2026**



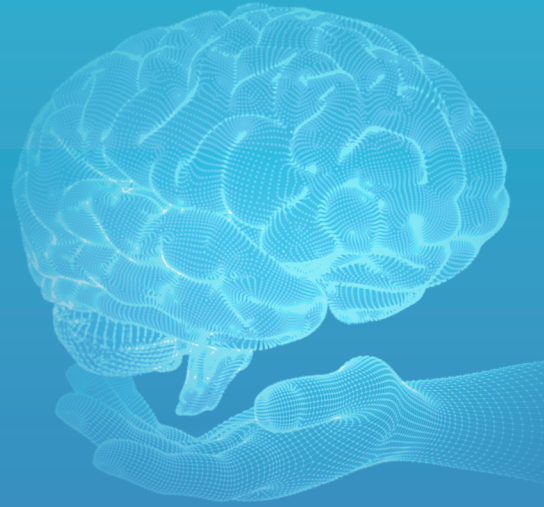

EDITORIAL BOARD

Editor in Chief

✉ **Sonay Aydın, MD, PhD**

Erzincan Binali Yıldırım University Faculty of Medicine, Department of Radiology, Erzincan, Türkiye

E-mail: sonay.aydin@erzincan.edu.tr

Section Editors and Scientific Editorial Board

Abdominal Radiology

✉ **Mecit Kantarcı, MD, PhD**

Atatürk University Faculty of Medicine, Department of Radiology, Erzincan, Türkiye

E-mail: akkanrad@hotmail.com

Emergency Radiology

✉ **Mehmet Ruhi Onur, MD**

Hacettepe University Faculty of Medicine, Department of Radiology, Ankara, Türkiye

E-mail: ruhionur@yahoo.com

Interventional Radiology

✉ **Erdal Karavaş, MD**

Bandırma 17 Eylül University Faculty of Medicine, Department of Radiology, Balıkesir, Türkiye

E-mail: ekaravas@bandirma.edu.tr

Neuroradiology and Artificial Intelligence

✉ **Bünyamin Ece, MD**

Kastamonu University Faculty of Medicine, Department of Radiology, Kastamonu, Türkiye

E-mail: bunyaminece@kastamonu.edu.tr

Thoracic Imaging and Breast Radiology

✉ **Gamze Durhan, MD**

Hacettepe University Faculty of Medicine, Department of Radiology, Ankara, Türkiye

E-mail: gamze.durhan@hacettepe.edu.tr

Musculoskeletal-Head and Neck Radiology

✉ **Volkan Kızılgöz, MD**

Erzincan Binali Yıldırım University Faculty of Medicine, Department of Radiology, Erzincan, Türkiye

E-mail: volkan.kizilgoz@erzincan.edu.tr

Statistical Consultant

✉ **Mehmet Karadağ, MD, PhD**

Hatay Mustafa Kemal University Faculty of Medicine, Department of Biostatistics and Medical Informatics, Hatay, Türkiye

E-mail: mehmet.karadag@mku.edu.tr

Scientific Advisory Board

Ece Bayram, MD, PhD

University of California San Diego, Department of Neurosciences, La Jolla, CA, United States

E-mail: ece.bayram@cuanschutz.edu

ORCID ID: 0000-0002-6875-4242

Ufuk Kuyruklu Yıldız, MD

Erzincan Binali Yıldırım University Faculty of Medicine, Department of Anesthesiology and Critical Care Medicine, Erzincan, Türkiye

E-mail: ukuyruklu yıldız@erzincan.edu.tr

ORCID ID: 0000-0001-6820-0699

Süreyya Barun, MD, PhD

Gazi University Faculty of Medicine, Department of Medical Pharmacology, Ankara, Türkiye

E-mail: barun@gazi.edu.tr

ORCID ID: 0000-0003-3726-8177

Mukadder Sunar, MD, PhD

Erzincan Binali Yıldırım University Faculty of Medicine, Department of Anatomy, Erzincan, Türkiye

E-mail: msunar@erzincan.edu.tr

ORCID ID: 0000-0002-6744-3848

VOLUME 3 / ISSUE 2

AUGUST
2026

Advanced Radiology and Imaging

advradiology.org

Please refer to the journal's webpage (<https://advradiology.org/>) for "Journal Policy" and "Instructions to Authors".

The editorial and publication process of the Advanced Radiology and Imaging are shaped in accordance with the guidelines of the ICMJE, WAME, CSE, COPE, EASE, and NISO. The journal is in conformity with the Principles of Transparency and Best Practice in Scholarly Publishing.

Advanced Radiology and Imaging is indexed in Türkiye Citation Index, IdealOnline, Zenodo, Scilit, Index of Academic Documents, Gale, J-Gate, Türkmedline and Sudoc.

The journal is published online.

Owner: Galenos Publishing House

Responsible Manager: Sonay Aydın



Publisher Contact

Address: Molla Gürani Mah. Kaçamak Sk. No: 21/1 34093 İstanbul, Türkiye

Phone: +90 (530) 177 30 97 / +90 (539) 307 32 03

E-mail: info@galenos.com.tr / yayin@galenos.com.tr

Web: www.galenos.com.tr

Publisher Certificate Number: 14521

Publication Date: August 2026

E-ISSN: 3023-784X

International scientific journal published quarterly.

CONTENTS

Research Articles

- 25 **Ultrasonographic Markers of Perforated Appendicitis in Children: A Retrospective Diagnostic Accuracy Study**
Ece Zengin, Elif Çiğdem Karataylı, Mehmet Emir Çevik, Hatice Kübra Özdemir, Tuğba Çavuş; Tokat, Kocaeli, Zonguldak, Ankara, Türkiye
- 32 **Incidental Degenerative Lumbar Disc Findings in Pediatric Patients: A Retrospective MRI Study Using the Pfirrmann Classification**
Özlem Çelik Aydın, Hatice Kübra Özdemir, Habibe Eser; Erzincan, Ankara, Türkiye
- 38 **Radiologic Anatomy of the Tracheobronchial Tree: CT Morphometric Analysis of Branching Angle**
Koray Bingöl, Hatice Çakır; Erzincan, Türkiye
- 44 **Impact of Ureteral Stone Size and Location on Hydronephrosis Severity: A Retrospective Non-contrast CT Study**
Muhammet Fırat Öztepe, Ali Osman Gülmez; Erzincan, Türkiye
- 50 **Diagnostic Yield of Routine Imaging Follow-up after Normal Hip Ultrasonography in Children with a Family History of Developmental Dysplasia of the Hip**
Orhan Avcı, Elanur Avcı, Bilgesu Arıkan Ergün; Zonguldak, Ankara, Türkiye