E-ISSN: 3023-784X

Advanced **Radiology** *and Imaging*

VOLUME 2 / ISSUE 1

**APRIL
2025**



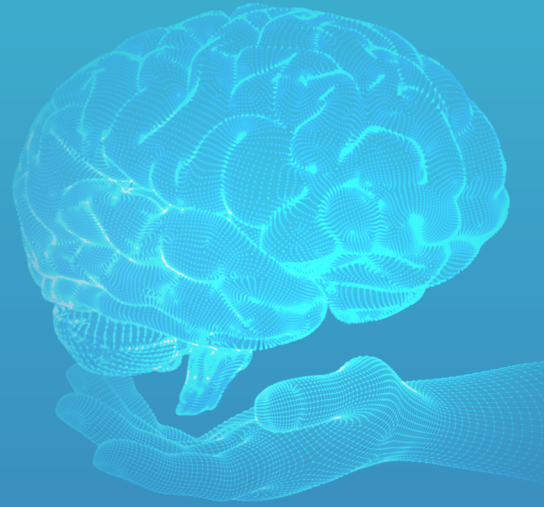

EDITORIAL BOARD

Editor in Chief

Sonay Aydın, MD, PhD

Erzincan Binali Yıldırım University Faculty of Medicine, Department of Radiology, Erzincan, Türkiye

E-mail: sonay.aydin@erzincan.edu.tr

ORCID ID: 0000-0002-3812-6333

Section Editors and Scientific Editorial Board

Abdominal Radiology

Mecit Kantarcı, MD, PhD

Atatürk University Faculty of Medicine, Department of Radiology, Erzincan, Türkiye

E-mail: akkanrad@hotmail.com

ORCID ID: 0000-0002-1043-6719

Emergency Radiology

Mehmet Ruhi Onur, MD

Hacettepe University Faculty of Medicine, Department of Radiology, Ankara, Türkiye

E-mail: ruhionur@yahoo.com

ORCID ID: 0000-0003-1732-7862

Interventional Radiology

Erdal Karavaş, MD

Bandırma 17 Eylül University Faculty of Medicine, Department of Radiology, Balıkesir, Türkiye

E-mail: ekaravas@bandirma.edu.tr

ORCID ID: 0000-0001-6649-3256

Neuroradiology and Artificial Intelligence

Büyümin Ece, MD

Kastamonu University Faculty of Medicine, Department of Radiology, Kastamonu, Türkiye

E-mail: buyaminece@kastamonu.edu.tr

ORCID ID: 0000-0001-6288-8410

Thoracic Imaging and Breast Radiology

Gamze Durhan, MD

Hacettepe University Faculty of Medicine, Department of Radiology, Ankara, Türkiye

E-mail: gamze.durhan@hacettepe.edu.tr

ORCID ID: 0000-0002-6281-9287

Musculoskeletal-Head and Neck Radiology

Volkan Kızılgöz, MD

Erzincan Binali Yıldırım University Faculty of Medicine, Department of Radiology, Erzincan, Türkiye

E-mail: volkan.kizilgoz@erzincan.edu.tr

ORCID ID: 0000-0003-3450-711X

Statistical Consultant

Mehmet Karadağ, MD, PhD

Hatay Mustafa Kemal University Faculty of Medicine, Department of Biostatistics and Medical Informatics, Hatay, Türkiye

E-mail: mehmet.karadag@mku.edu.tr

ORCID ID: 0000-0001-9539-4193

Scientific Advisory Board

Ece Bayram, MD, PhD

University of California San Diego, Department of Neurosciences, La Jolla, CA, United States

E-mail: ece.bayram@cuanschutz.edu

ORCID ID: 0000-0002-6875-4242

Ufuk Kuyrukluıldız, MD

Erzincan Binali Yıldırım University Faculty of Medicine, Department of Anesthesiology and Critical Care Medicine, Erzincan, Türkiye

E-mail: ukuyrukluıldiz@erzincan.edu.tr

ORCID ID: 0000-0001-6820-0699

Süreyya Barun, MD, PhD

Gazi University Faculty of Medicine, Department of Medical Pharmacology, Ankara, Türkiye

E-mail: barun@gazi.edu.tr

ORCID ID: 0000-0003-3726-8177

Mukadder Sunar, MD, PhD

Erzincan Binali Yıldırım University Faculty of Medicine, Department of Anatomy, Erzincan, Türkiye

E-mail: msunar@erzincan.edu.tr

ORCID ID: 0000-0002-6744-3848

VOLUME 2 / ISSUE 1

APRIL
2025

Advanced Radiology and Imaging

advradiology.org

Please refer to the journal's webpage (<https://advradiology.org/>) for "Journal Policy" and "Instructions to Authors".

The editorial and publication process of the Advanced Radiology and Imaging are shaped in accordance with the guidelines of the ICMJE, WAME, CSE, COPE, EASE, and NISO. The journal is in conformity with the Principles of Transparency and Best Practice in Scholarly Publishing.

Advanced Radiology and Imaging is indexed in Türkiye Citation Index, IdealOnline, Zenodo, Scilit, and Index of Academic Documents.

The journal is published online.

Owner: Galenos Publishing House

Responsible Manager: Sonay Aydın



Publisher Contact

Address: Molla Gürani Mah. Kaçamak Sk. No: 21/1 34093 İstanbul, Türkiye

Phone: +90 (530) 177 30 97 / +90 (539) 307 32 03

E-mail: info@galenos.com.tr / yayin@galenos.com.tr

Web: www.galenos.com.tr

Publisher Certificate Number: 14521

Publication Date: April 2025

E-ISSN: 3023-784X

International scientific journal published quarterly.

CONTENTS

Research Articles

- 1 Sacroiliac Joint Variants: Insights from a Retrospective Computed Tomography Study**
Emre Utkan Büyükcera, Sezer Kula, Kemal Buğra Memiş, Iğdır, Ankara, Türkiye
- 5 Tomographic Assessment of Normal Abdominal Muscle Thickness Values in Adolescents**
Hatice Kübra Özdemir, Ayşegül Kayhan; Konya, Türkiye
- 8 Diagnostic Value of Apparent Diffusion Coefficient in Differentiating Benign and Malignant Focal Liver Lesions**
Elnur Aliyev, Kemal Niyazi Arda, Mustafa Koyun; Ankara, Kastamonu, Türkiye
- 14 Pediatric Left Ventricular Non-compaction Cardiomyopathy: Radiological and Echocardiographic Imaging Findings**
Şükriye Yılmaz, Hasan Bulut, Özkan Kaya; Ankara, Türkiye

Case Report

- 20 Giant Bladder Diverticulum Presenting with Bilateral Inguinal Pain and Dysuria**
Tuğba Çavış, Cansu Bozkurt, Çetin Kocabıyık, Özgür Çınar, Selahattin Bedir, Kemal Niyazi Arda; Ankara, Türkiye